



Tuesday, February 28, 12

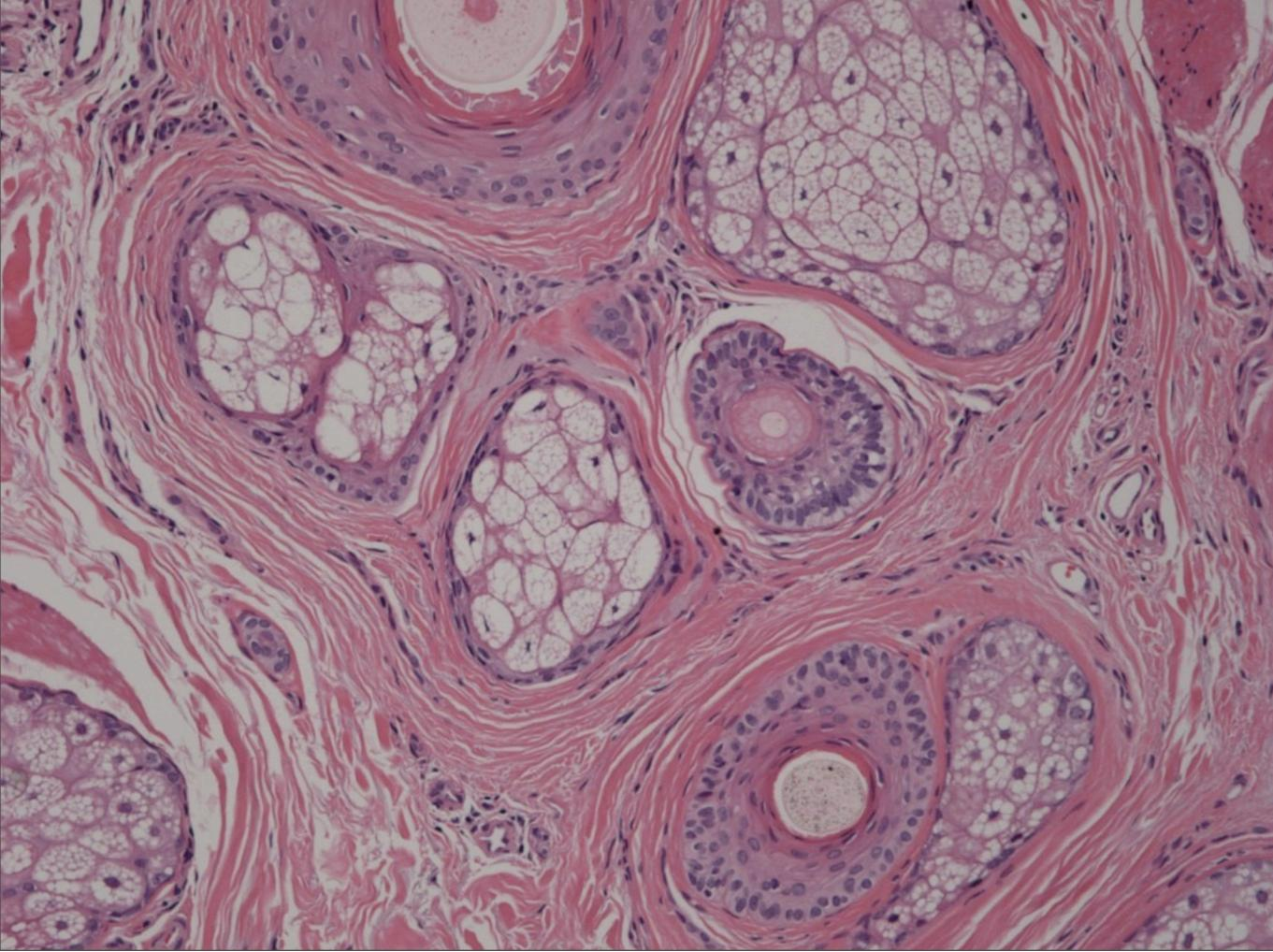

Tuesday, February 28, 12

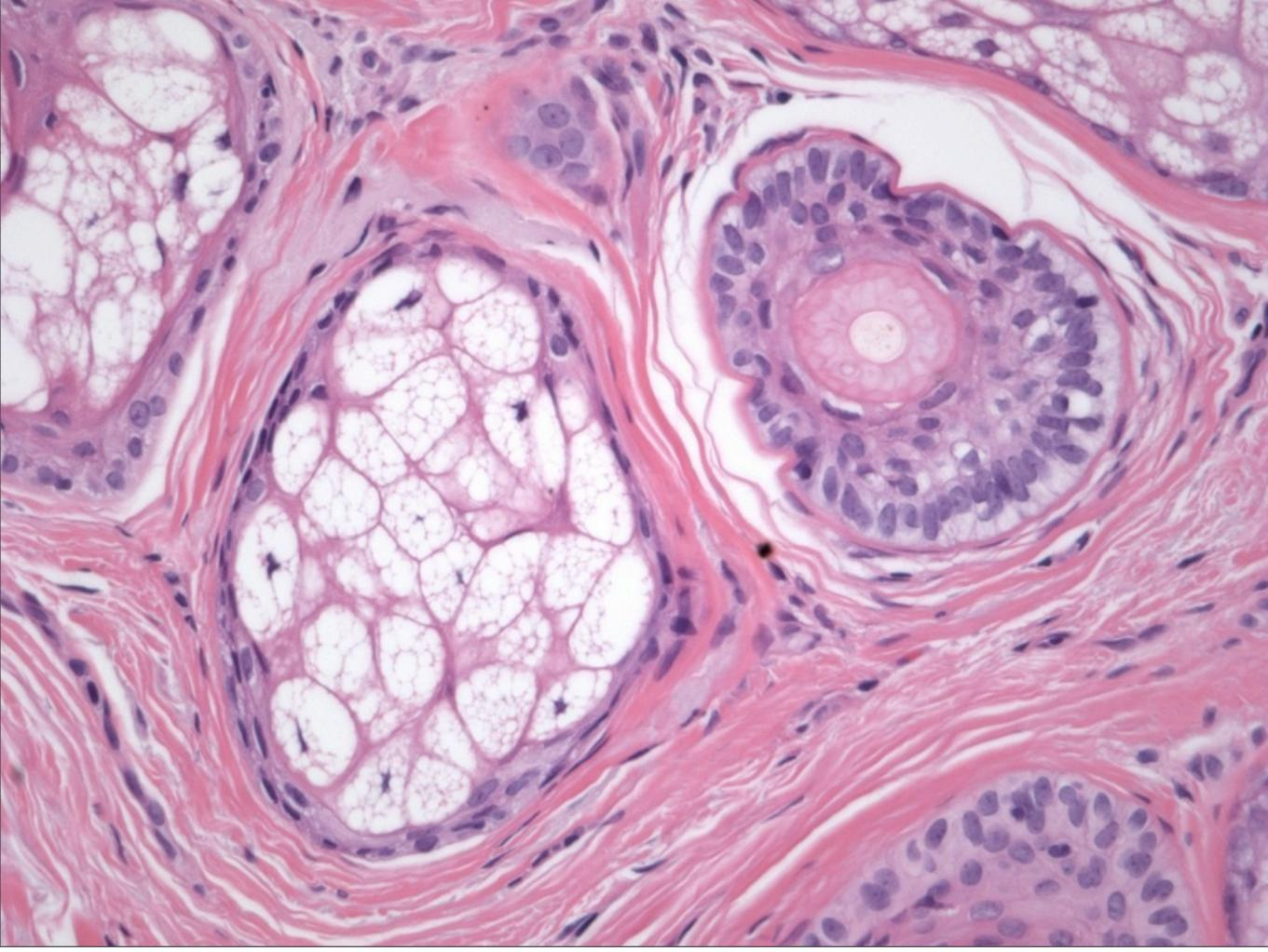

Tuesday, February 28, 12

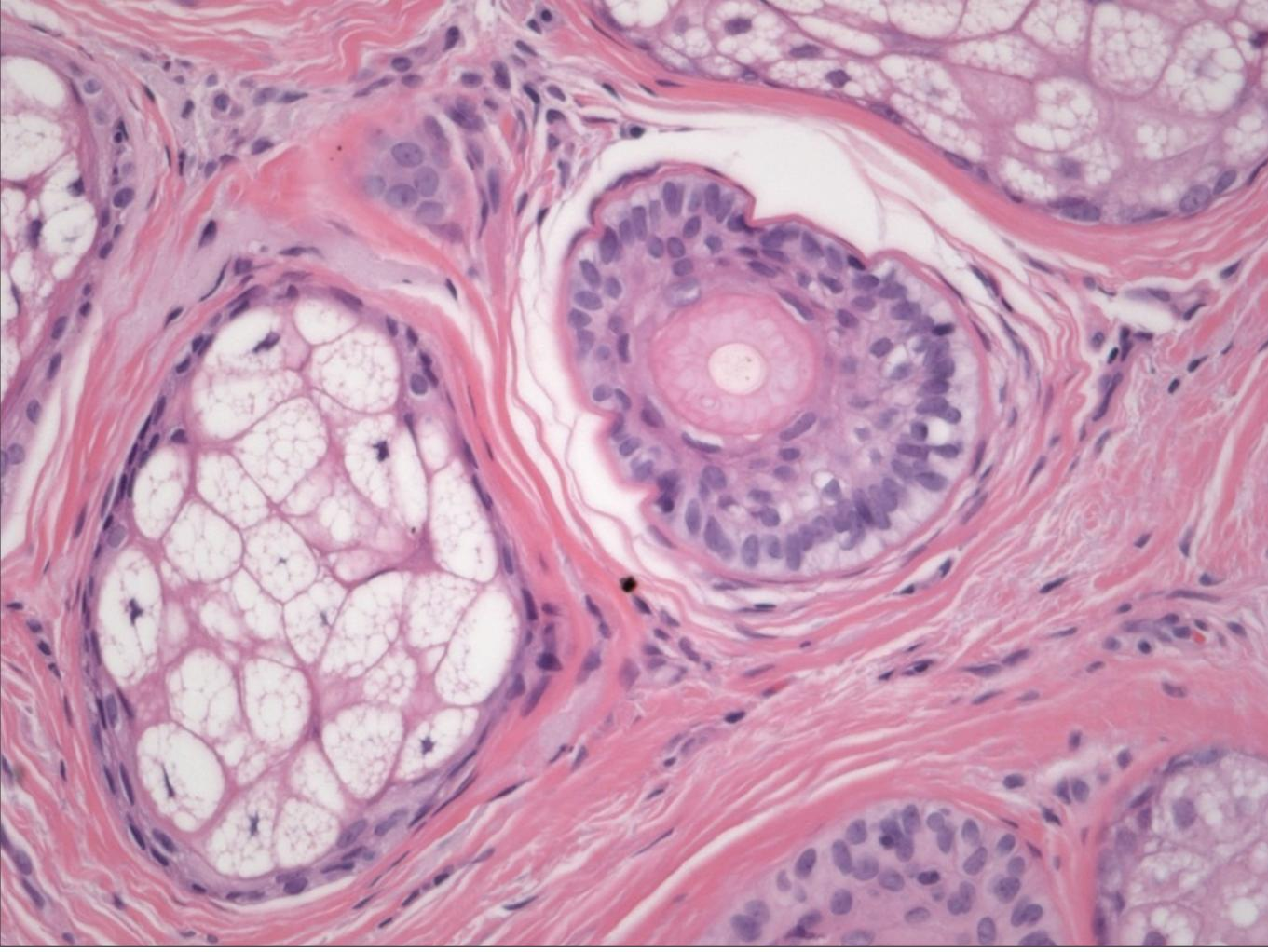

Tuesday, February 28, 12



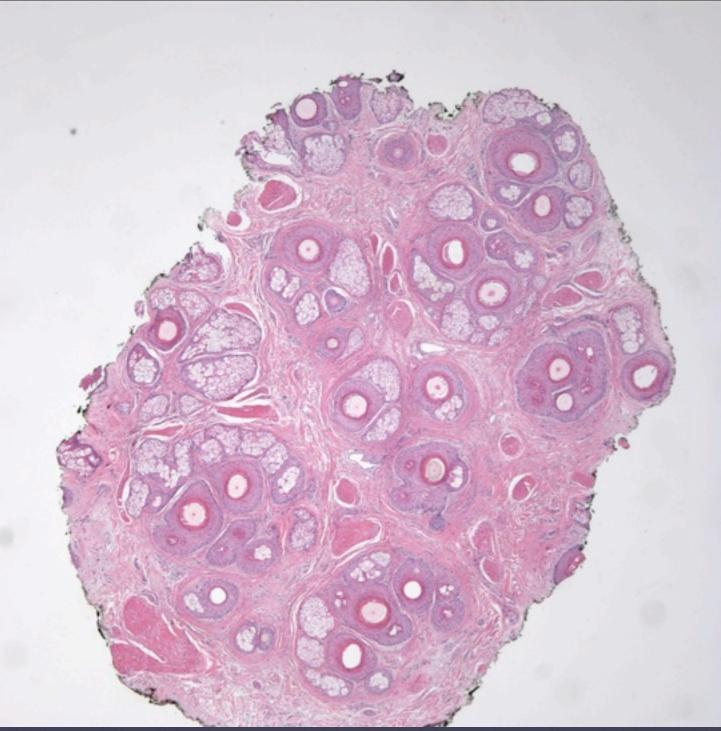

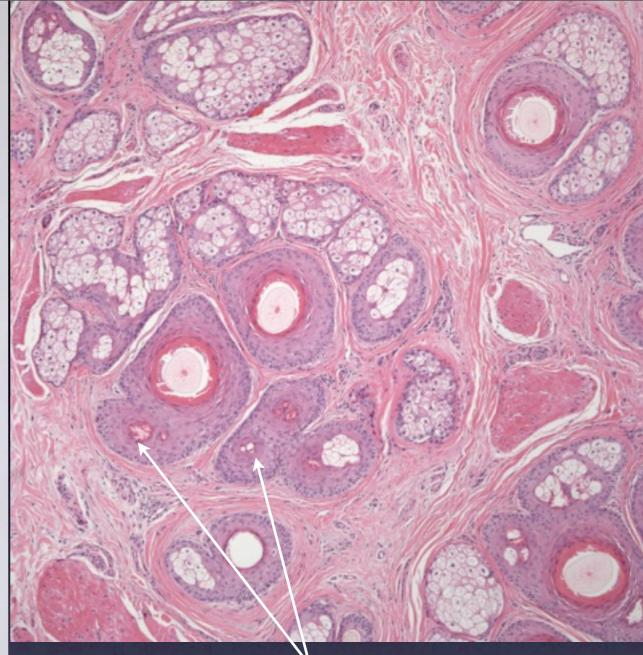

Vellus hairs

Normal total follicle numbers

Increased vellus hairs with relative sebaceous gland hyperplasia